Planches anatomiques

LES RÉGIONS CORPORELLES VUE ANTÉRIEURE ET VUE POSTÉRIEURE

Vue postérieure



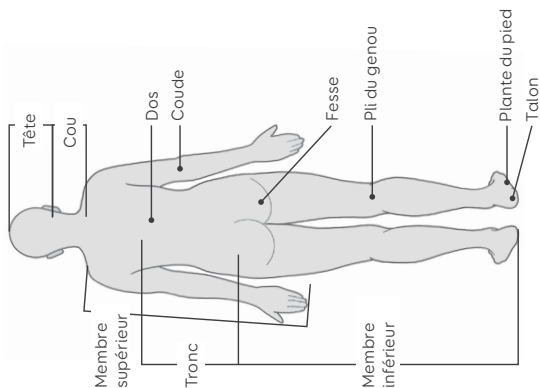

Vue antérieure



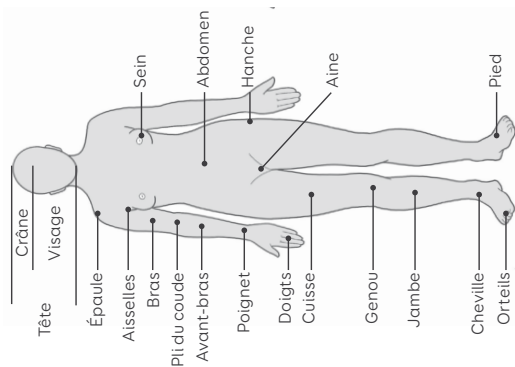

L'APPAREIL OSSEUX



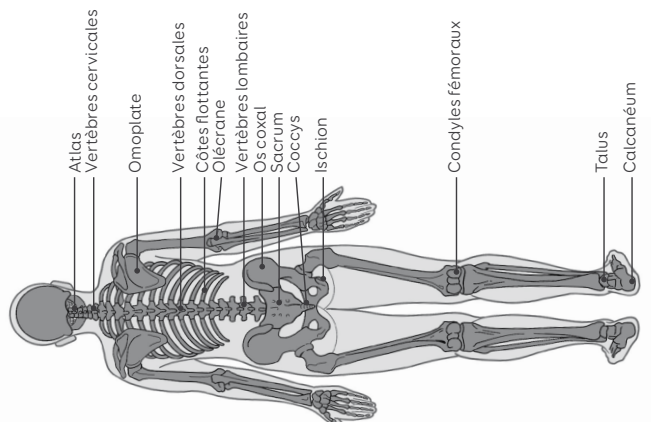

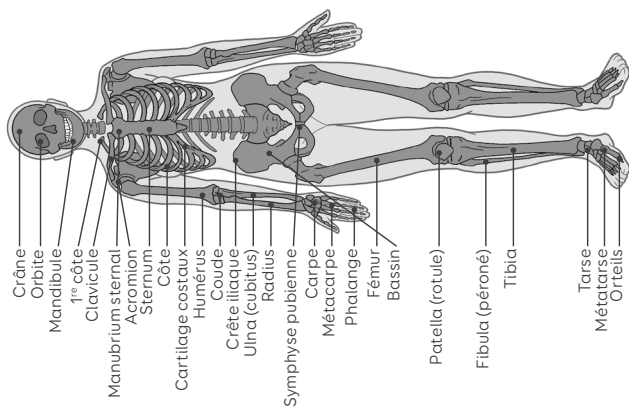

L'APPAREIL MUSCULAIRE

